Laryngopharyngeal reflux disease (LPRD) – Review article

Author:

Toshimi Chiba, M.D., Ph.D.

Division of Internal Medicine, Department of Oral Medicine, Iwate Medical University, Morioka, Iwate, 020-8505, Japan

Correspondence to:

Toshimi Chiba, M.D., Ph.D.

Division of Internal Medicine, Department of Oral Medicine Iwate Medical University 19-1 Uchimaru Morioka, Iwate, 020-8505 Japan

Phone: +81-19-651-5111 Fax: +81-19-654-3281

Email: toschiba@iwate-med.ac.jp

Key words: LPRD, GERD, acidrelated disease, 24-h esophageal pH monitoring, periodontitis, sleep disorder, otolaryngology disease, treatment, PPI, PCAB

Abstract

Laryngopharyngeal reflux disease (LPRD) is caused by the back-flow of stomach contents and/or gastric acid into the laryngopharynx. Symptoms of laryngopharyngeal reflux (LPR) include hoarseness, sore throat, throat-clearing, chronic cough, globus sensation, dysphagia, and LPRD is diagnosed postnasal drip. approximately 10% of patients presenting to outpatient otolaryngology clinics and in more than 50% of patients presenting with voice complaints. Gastroesophageal reflux disease (GERD) and LPRD may be associated with periodontitis, sleep disorders, and otolaryngology disease. Gastric acid reflux with LPRD is thought to cause laryngeal granulomas. The most useful endolaryngeal signs for diagnosing LPRD are erythema, edema, and interarytenoid hypertrophy. Ambulatory 24-h dualprobe pH monitoring can be misleading; falsepositive outcomes may occur due to artifacts in the upper probe, and false-negative outcomes can occur as a result of the intermittent character of reflux episodes. In patients with LPRD, proton pump inhibitors (PPIs) have been shown to significantly improve reflux laryngitis. However, some patients are resistant to antacid therapy. Nocturnal acid breakthrough (NAB) on PPI has been suggested as one reason for resistance to PPI therapy. Administration of a PPI with the additional bedtime administration of a histamine-2 receptor antagonist has been shown to be an effective treatment of LPRD with NAB. Recently, potassium-competitive acid blockers have been proposed as an effective treatment of antacidresistant disease.

1. Introduction

Gastroesophageal reflux (GER), defined as the entry of gastric contents into the esophagus, is a common disorder encountered in clinical practice and is usually treated with proton pump inhibitors (PPIs). Laryngopharyngeal (LPRD) is similarly reflux disease common, particularly in patients with vocal disorders (1). Several studies have reported that PPI treatment of LPRD can improve ear, nose, and throat (ENT) symptoms, although symptom improvement usually requires higher doses of PPIs and a longer treatment time than for typical reflux symptoms (2,3,4,5).

The current management of LPRD includes life style changes, Histamine-2 receptor antagonist (H2RA) therapy, PPI therapy, or a combination of H2RA and PPI therapies, with treatment duration of 1-6 months (6).

LPRD has a significant impact on health-related quality of life (HRQOL). In addition to suffering from heartburn and abdominal pain, patients may worry that these symptoms represent an early warning sign of cancer (7). Hence, the effect of PPI therapy on HRQOL is an important component of treatment (5).

In this article, we review the definition, epidemiology, pathophysiology, symptoms, examination, diagnosis, and treatment of LPRD.

2. Definition

Gastroesophageal disease reflux (GERD) is disorder a common characterized by acid regurgitation and heartburn. Gastric reflux can affect organs other than the esophagus; subsets of gastric reflux include atypical reflux, extraesophageal reflux, reflux laryngitis, and LPR. LPRD is caused by the backflow of stomach contents and/or gastric acid into the laryngopharynx (8).Common presenting symptoms of LPR include hoarseness, sore throat, throatclearing, chronic cough, globus sensation, dysphagia, and postnasal drip (3,9). The effects of gastric reflux on the larynx direct exposure include gastric contents, a vagal-mediated reflex, a secondary increase in throat-clearing, and increased laryngeal muscle tone (10).

3. Epidemiology

It has been estimated that 15 to 20% of patients presenting to otolaryngologist complain of chronic cough, globus sensation, dysphonia, or sore throat (11). LPRD is diagnosed in approximately 10% of patients presenting to outpatient otolaryngology clinics, and in more than 50% of patients presenting with voice complaints (12). Fewer than 40% of LPRD patients report typical symptoms of GERD, such as heartburn (3,13,14). In contrast, 44% of the adult US population report GERD symptoms at least once a month, 20% report at least once a week, and 7% report daily symptoms (15). Although there is significant overlap between **LPRD** symptoms and other disease processes,

LPRD should be suspected when laryngeal edema or erythema is observed in a patient with classic LPRD symptoms.

4. Pathophysiology

In LPRD, gastric acid reflux is thought to cause laryngeal granuloma formation (16) (Figure 1-a). Mechanical stimulation, such as vocal cord abuse, endotracheal intubation, and coughing, contribute granuloma may also to formation (17). LPRD patients have significantly longer acid reflux time in the upper esophagus than do control patients. An upper esophageal pH of 5 is an appropriate cutoff for the diagnosis of LPRD (18). Nocturnal acid breakthrough (NAB) also appears to contribute to LPRD pathophysiology, and may be one of the causes of LPRD resistance to PPI therapy (19).

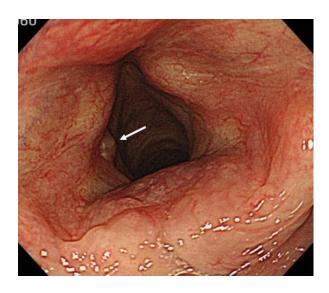

Figure 1-a. Endoscopic view of vocal fold granuloma. Granuloma visualized with White Light Endoscopy (WLE)

5. Examination

Ambulatory 24-h dual-probe pH monitoring is considered the gold standard for LPR diagnosis. However, this method can be misleading; false-positive outcomes can occur due to artifacts in the upper probe, and false-negative outcomes can occur as a result of the intermittent character of reflux episodes (20, 21).

Endoscopic findings and quantification of esophageal acid exposure may help to predict the longterm outcome of medical therapy in LPRD (3). The endolaryngeal signs considered most useful in diagnosing LPRD include erythema, edema, and interarytenoid hypertrophy (6,22). An clinical accurate assessment of endoscopic laryngeal findings can be difficult (23), but a combination of white light endoscopy (WLE) and Narrow Band (NBI) Imaging may enable detection of benign vocal fold lesions (24) (Figure 1-b).

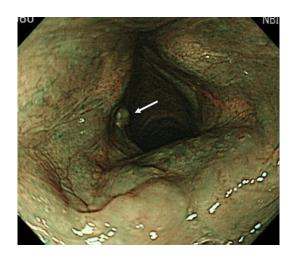

Figure 1-b: Endoscopic view of vocal fold granuloma. Granuloma visualized with Narrow Band Imaging (NBI)

6. Symptoms and Diagnosis

The diagnosis of LPRD is based on a combination of the patient's history, symptoms, and laryngeal signs observed during laryngoscopy. The more signs and symptoms a patient has, in the absence of other potential causes, the more likely the diagnosis of LPRD. As such, LPRD can be considered a "diagnosis of exclusion". A positive response to a 4-month trial of 40mg PPI twice-daily confirms the diagnosis of LPRD. However, non-response does not exclude LPRD (6, 25).

Ambulatory 24-h esophageal pH monitoring, once considered the "gold

standard" for diagnosing reflux (26,27,28), is less sensitive for diagnosing extraesophageal manifestations of reflux, such as GERD-related laryngitis. pH monitoring of the distal esophagus, the proximal esophagus, and the hypopharynx was only 70%, 50%, and 40% sensitive, respectively, for detecting reflux (29,30). Emerging data suggest that pH monitoring has a poor sensitivity for establishing cause and effect associations between reflux and laryngeal signs. For example, abnormal pH findings do not predict responses to therapy (31,32), and patients with without proximal or hypopharyngeal reflux acid report improvement in laryngeal symptoms following medical treatment. Despite this, many gastroenterologists report that pH monitoring remains among the most useful tests for evaluating patients with GERD-related laryngitis.

Many symptoms have been associaтед with LPRD, including abnormal voice characteristics such as tension, hard glottal musculoskeletal attack, glottal fry, restricted tone placement, and hoarseness (33).

Digital laryngeal videostroboscopy (LVS) has revealed that PPI therapy improves LPRD findings, including supraglottic edema and erythema, glottis edema, and subglottic edema and erythema. Notably, a clinical grading scale for LPRD was found to be a valid clinical tool for following response to PPI therapy (34).

7. Complications

7.1. Periodontitis

GERD has been shown to be an independent risk factor for chronic periodontitis, regardless of the presence of

other established risk factors such as dental caries, tobacco use, or a history of calcium channel blocker, cyclosporine, or phenytoin use (35).Significant associations between GERD, tooth loss, and functional dyspepsia (FD) have been observed in women, but not in men. Furthermore, a significant relationship exists between tooth loss and components of FD, such as early satiety (36). However. association the between periodontitis and LPRD remains unclear.

7.2. Sleep disorders

Previous research has demonstrated an association between GERD and sleep disturbances, such as obstructive sleep apnea (OSA), daytime sleepiness, and insomnia (37). In patients with OSA, LPR is accompanied by both respiratory and spontaneous arousals (38).

7.3. Otolaryngology disease

A higher incidence of pharyngeal acid reflux has been observed in patients with chronic rhinosinusitis (CRS) compared with control patients. Results from fluorometric pepsin assays correlate

with results of 24-hour dual-probe monitoring in patients with LPR. Furthermore, LPR is frequently noted in children with otitis media with effusion (OME) (39). These data suggest an association between CRS and LPR (40).

8. Treatment

Patients with extraesophageal manifestations of GERD may require higher doses of acid suppressive therapy and longer treatment duration to control their symptoms (41). PPI therapy may aid in the diagnosis and treatment of atypical GERD affecting the larynx when used as a therapeutic trial in patients with symptoms suggesting LPR (28,42,43,44). Placebo-controlled studies of PPIs in LPRD demonstrated a significant laryngitis improvement in reflux following PPI treatment (45.46).However, several recent reviews have concluded that, to date, the data are insufficient to support the regular use of PPIs in LPRD (47,48,49). An alternative therapeutic strategy is anti-reflux surgery, such as Nissen fundoplication (50).

Some LPRD patients are resistant to antacid therapy (51). One reasons for PPI resistance in LPRD may be mutations in cytochrome P450, which can lead to altered metabolism of PPIs (52,53,54). Recently, potassium-competitive acid blockers (P-CABs) have been shown to be an effective treatment for acid-related diseases (ARDs), and are particularly effective in healing reflux esophagitis. P-CABs inhibit gastric acid secretion, exhibit a rapid onset of action, and lead to prolonged control of gastric acidity. P-CABs may improve the management of ARDs in the near future (55).

Adding a H2RA to PPI therapy is a common practice in patients with NAB. Pharyngeal, laryngeal, and esophageal symptoms improve after taking the additional bedtime dose of H2RA. Hence, the administration of a PPI with an additional bedtime dose of H2RA was thought to be an effective treatment of LPRD (19). Unfortunately, the combination of PPI and H2RA therapy only reduces NAB during the introduction of therapy (56); the efficacy of the H2RA

decreases with continuous administration (57).

The proton pump is present in seromucinous cells and in ducts within the human larynx. The presence of the proton pump in human laryngeal seromucinous glands may explain the heightened laryngeal sensitivity in patients with chronic laryngitis due to LPRD. In these patients, PPIs may exert their effects in the larynx, which may explain some of the treatment controversies surrounding LPRD (58).

9. Conclusions

LPRD is a gastric acid-related disease that is usually diagnosed by otolaryngologists and gastroenterologists. LPRD is related to periodontitis, sleep disorders, and otolaryngeal disease. Future studies are required to clarify the pathophysiology and treatment of LPRD.

Conflict of Interest

The authors have no conflicts of interest in connection with the publication of this manuscript.

References

- 1. Koufman JA, Amin MR, Panetti M. Prevalence of reflux in 113 consecutive patients with laryngeal and voice disorders.

 Otolaryngol Head Neck Surg 2000;123:385-388.
- 2. Richer JE. Typical and atypical manifestations of gastroesophageal reflux disease. Gastroenterol Clin North Am 1996;25:75-102.
- 3. Koufman JA. The otolaryngologic manifestations of gastroesophageal reflux disease. Laryngoscope 1991;101(Suppl 53):1-78.
- 4. Poelmans J, Tack J, Feenstra L. Prospective study on the incidence of chronic ear complains related to gastroesophageal reflux and on the outcome of antireflux therapy. Ann Otol Rhinol Laryngol 2004;99:1419-1426.
- 5. Chiba T, Kudara N, Abiko Y, et al. Effects of proton pump inhibitors in patients with laryngopharyngeal reflux disease. Hepatogastroenterology 2011;58:1580-1582.

- 6. Ahmed TF, Khandwala F, Abelson T, et al. Chronic Laryngitis associated with gastroesophageal reflux: prospective assessment of differences in practice patterns between gastroenterologists and ENT physicians. Am J Gastroenterol 2006;101:470-478.
- 7. Lenderking WR, Hillson E, Crawley JA, et al. The clinical characteristics and impact of laryngopharyngeal reflux disease on health-related quality of life. Value in Health 2003; 6:560-565.
- 8. Hopwood D. Oesophageal damage and defence in reflux oesophaggitis: pathophysiological and cell biological mechanisms. Prog Histochem Cytochem 1997;32:1-42.
- 9. Vaesi MF, Hicks DM, Abelson TI, Richter JE. Laryngeal signs and symptoms and gastroesophageal reflux disease (GERD): a critical assessment of cause and effect association. Clin Gastroenterol Hepatol 2003;1:333-344.

- 10. Monini S, Di Stadio A, Vestri A, Barbara M. Silent reflux: ex juvantibus criteria for diagnosis and treatment of laryngeal disorders. Acta Otolaryngol. 2006;126:866-871.
- 11. Mesallam TA, Stemple JG, Sobeih TM, Elluru RG. Reflux symptom index versus reflux finding score. Ann Otol Rhinol Laryngol 2007;116:436-440.
- 12. Fraser AG. Review article: gastro-oesophageal reflux and laryngeal symptoms. Aliment Pharmacol Ther 1994;8:265-272.
- 13. Becker V, Bajbouj M, Waller K, et al. Clinical trial: persistent gastro-oesophageal reflux symptoms despite standard therapy with proton pump inhibitors a follow-up study of intraluminal-impedance guided therapy. Aliment Pharmacol Ther 2007;26:1355-1360.
- 14. Sifrim D, Castell D, Dent J, Kahrilas PJ. Gastro-oesophageal reflux monitoring: review and consensus report on detection and definitions of acid, non-acid, and gas reflux. Gut 2004;53:1024-1031.

- 15. Locke GR 3rd, Tally NJ, Fett SL, et al. Prevalence and clinical spectrum of gastroesophageal reflux: a population-based study in Olmsted County, Minnesota. Gastroenterology 1997;112:1448-1456.
- 16. Tauber S, Gross M, Issing WJ. Association of laryngopharyngeal symptoms with gastroesophageal reflux disease. Laryngoscope 2002;112:879-886.
- 17. Shimazu R, Kuratomi Y, Aoki S, Inokuchi A. Laryngeal granuloma in experimental rats with gastroesophageal reflux disease and mechanically injured vocal cord mucosa. Ann Otol Rhinol Laryngol. 2014;123:247-251.
- 18. Tokashiki R, Nakamura K, Watanabe Y, et al. The relationship between esophagoscopic findings and total acid reflux time below pH 4 and pH 5 in the upper esophagus in patients with laryngopharyngeal reflux disease (LPRD). Auris Nasus Larynx 2005;32:265-268.
- 19. Sato K. Laryngopharyngeal reflux disease with nocturnal gastric acid breakthrough while on proton pump

- inhibitor therapy. Eur Arch Otorhinolaryngol 2006;263:1121-1126.
- 20. Merati AL, Lim HJ, Ulualp SO, et al. Meta-analysis of upper probe measurements in normal subjects and patients with laryngopharyngeal reflux. Ann Otol Rhinol Laryngol 2005;114:177-182.
- 21. Ford CN. Evaluation and management of laryngopharyngeal reflux. JAMA 2005;294:1534-1540.
- 22. Book DT, Rhee JS, Toohill RJ, Smith TL. Perspectives in laryngopharyngeal reflux: an international survey. Laryngoscope 2002;112:1399-1406.
- 23. Branski RC, Bhattacharyya N, Shapiro J. The reliability of the assessment of endoscopic laryngeal findings associated with laryngopharyngeal reflux disease. Laryngoscope 2002;112:1019-1024.
- 24. Dippold S, Nusseck M, Richter B, Echternach M. The use of narrow band imaging for the detection of benign lesions of the larynx. Eur Arch Otorhinolaryngol 2016: DOI 10.1007/s00405-016-4300-2.

- 25. Mahieu HF. Review article: the laryngological manifestations of reflux disease: why the skepticism? Aliment Pharmacol Ther 2007;26 (Suppl 2):17-24.
- 26. Jacob P, Kahrilas PJ, Herzon G. Proximal esophageal pHmetry in patients with 'reflux laryngitis'. Gastroenterology 1999;100:305-310.
- 27. Shaker R, Milbrath M, Ren J, et al. Esophagopharyngeal distribution of refluxed gastric acid in patients with reflux laryngitis.

 Gastroenterology 1995;109:1575-1582.
- 28. Ylitalo R, Lindestad PA, Remal S. Symptoms, laryngeal findings, and 24-hour pH monitoring in patients with suspected gastroesophago-pharyngeal reflux. Laryngoscope 2001;111:1735-1741.
- 29. Vaezi MF, Schroeder PL, Richter JE. Reproducibility of proximal probe pH parameters in 24-hour ambulatory esophageal pH monitoring. Am J Gastroenterol 1997;92:825-829.
- 30. Shaker R, Bardan E,GuC, et al. Intrapharyngeal distribution of gastric acid

- refluxate. Laryngoscope 2003;113:1182-1191.
- 31. Park W, Hicks DM, Khandwala F, et al. Laryngopharyngeal reflux (LPR): Prospective cohort study evaluating optimal dose of PPI therapy and pre-therapy predictors of response. Laryngoscope 2005;115:1230-1238.
- 32. Ulualp SO, Toohill RJ, Shaker R. Outcomes of acid suppressive therapy in patients with posterior laryngitis. Otolaryngol Head Neck Surg 2001;124:16-22.
- 33. Ross JA, Noordzji JP, Woo P. Voice disorders in patients with suspected laryngo-pharyngeal reflux disease. J Voice 1998;12:84-88.
- 34. Beaver ME, Stasney CR, Weitzel E, et al. Diagnosis of laryngopharyngeal reflux disease with digital imaging. Otolaryngol Head Neck Surg 2003;128:103-108.
- 35. Song JY, Kim HH, Cho EJ, Kim TY. The relationship between gastroesophageal reflux disease and chronic periodontitis. Gut liver 2014;8:35-40.

- 36. Adibi P, Keshteli AH, Saneei M, et al. Relationship between Tooth Loss. Functional Dyspepsia Gastroand Esophageal Reflux Disorder among Isfahani Adults. Arch Med Iran 2016;19:123-130.
- 37. Zee PC, Turek FW. Sleep and health: Everywhere and in both directions. Archives of internal medicine. 2006;166:1686-1688.
- 38. Suzuki M, Saigusa H, Kurogi R, et al. Arousals in obstructive sleep apnea patients with laryngopharyngeal and gastroesophageal reflux. Sleep Med 2010;11:356-360.
- 39. Górecka-Tuteja A, Jastrzębska I, Składzień J, Fyderek K. Laryngopharyngeal reflux in children with chronic otitis media with effusion. J Neurogastroenterol Motil. 2016;22:452-458.
- 40. Ozmen S, Yücel OT, Sinici I, et al. Nasal pepsin assay and pH monitoring in chronic rhinosinusitis. Laryngoscope. 2008;118:890-894.

- 41. Harding SM, Richter JE, Guzzo MR, et al. Asthma and gastroesophageal reflux: acid suppressive therapy improves asthma outcome. Am J Med 1996;100:395-405.
- 42. Shaw GY, Searl JP, Young JL, et al. Subjective, laryngoscopic, and acoustic measurements of laryngeal reflex before and after treatment with omeprazole. J Voice 1996;10:410-418.
- 43. Shaw GY, Searl JP. Laryngeal manifestation of gastroesophageal reflux before and after treatment with omeprazole. South Med J 1997;11:1115-1122.
- 44. Hanson DG, Conley D, Jitang J, et al. Role of esophageal pH recording in management of chronic laryngitis: an overview. Ann Otol Rinol Laryngol Suppl 2000;184:4-9.
- 45. El-Serag HB, Lee P, Buchner A, et al. Lansoprazole treatment of patients with chronic idiopathic laryngitis: a placebocontrolled trial. Am J Gastroenterol 2001;96:979-983.
- 46. Noordzij JP, Khidr A, Evans BA, et al. Evaluation of omeprazole in the treatment

- of reflux laryngitis: a prospective, placebocontrolled, randomized, double-blind study. Laryngoscope 2001;111:2147-2151.
- 47. Karkos PD, Wilson JA. Empiric treatment of laryngopharyngeal reflux with proton pump inhibitors: a systematic review. Laryngoscope 2006;116:144-148.
- 48. Hopkins C, Yousaf U, Pedersen M. Acid reflux treatment for hoarseness. Cochrane Database Syst Rev. 2006;25:CD005054.
- 49. Sen P, Georgalas C, Bhattacharyya AK. A systematic review of the role of proton pump inhibitors for symptoms of laryngopharyngeal reflux. Clin Otolaryngol 2006;31:20-24.
- 50. Lindstrom DR, Wallace J, Loehrl TA, et al. Nissen fundoplication surgery for extraesophageal manifestations of gastroesophageal reflux (EER). Laryngoscope 2002;112:1762-1765.
- 51. Bough IDJr, Sataloff RT, Castell DO, et al. Gastroesophageal reflux laryngitis resistant to omeprazole therapy. J Voice 1995;9:205-211.

- 52. Adachi K, Katsube T, Kawamura A, et al. CYP2C19 genotype status and intragastric pH during dosing with lansoprazole or rabeprazole. Alim Pharmacol Ther 2000;14:1259-1266.
- 53. Ishizaki T, Horai Y. Review article: cytochrome P450 and the metabolism of proton pump inhibitors--emphasis on rabeprazole. Alim Pharmacol Ther 1999;13 (Suppl 3):27-36.
- 54. Shirai N, Furuta T, Moriyama Y, et al. Effects of CYP2C19 genotypic differences in the metabolism of omeprazole and rabeprazole on intragastric pH. Alim Pharmacol Ther 2001;15:1929-1937.
- 55. Inatomi N, Matsukawa J, Sakurai Y, Otake K. Potassium-competitive acid blockers: Advanced therapeutic option for

- acid-related diseases. Pharmacol Ther 2016;168:12-22.
- 56. Fackler WK, Ours TM, Vaezi MF, Richter JE. Long term effect of H2RA therapy on nocturnal gastric acid breakthrough. Gastroenterology 2002;122:625-632.
- 57. Adachi K, Komazawa Y, Fujishiro H, et al. Nocturnal gastric acid breakthrough during the administration of rabeprazole and ranitidine in *Helicobacter pylori*negative subjects: effects of different regimens. J Gastroenterol 2003;38:830-835.
- 58. Altman KW, Waltonen JD, Hammer ND, et al. Proton pump (H+/K+-ATPase) expression in human laryngeal seromucinous glands. Otolaryngol Head Neck Surg 2005;133:718-724.